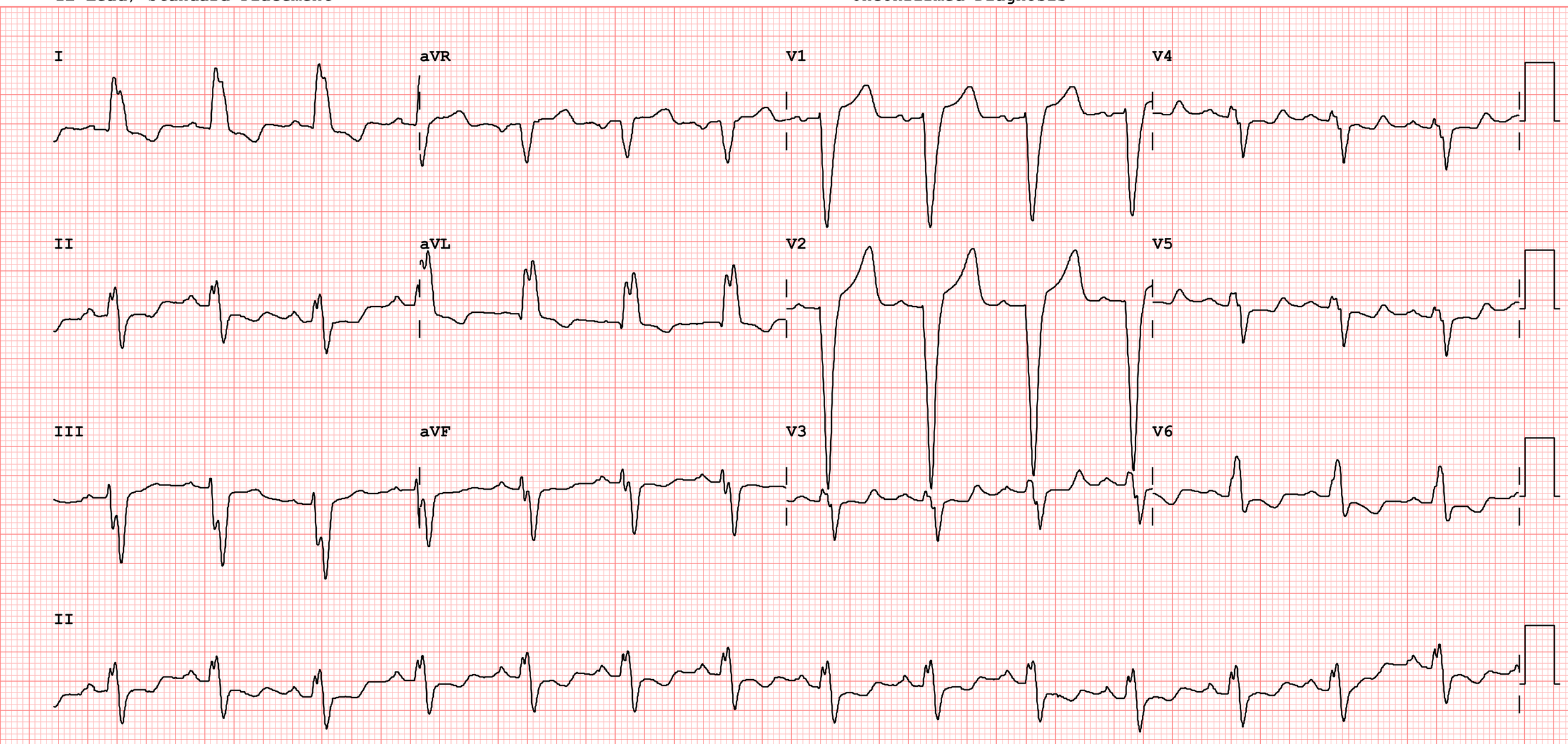
**POTLA PELLI SARASWATHI** 18/07/2024 11:36:29

70 Years Female SRINIVASA HEART CENTRE,HNK,WGL.

| | | | |
|---|---|---|---|
| Rate | 86 | . SINUS RHYTHM | normal P axis, V-rate 50- 99 |
| RR | 698 | . LEFT BUNDLE BRANCH BLOCK | QRSd>120, broad/notched R |
| PR | 180 | | |
| QRSD | 158 | | |
| QT | 428 | | |
| QTcB | 512 | | |
| QTcF | 482 | | |
| --AXIS-- | | | |
| P | 53 | | |
| QRS | -31 | | |
| T | 180 | | |

- ABNORMAL ECG -

12 Lead; Standard Placement Unconfirmed Diagnosis




Device: Speed: 25 mm/sec Limb: 10 mm/mV Chest: 10.0 mm/mV F 60~ 0.15-150 Hz 100B CL P?